

Patient presented with multiple infected teeth and periodontal disease, accompanied by significant bone loss in both jaws, unsuitable for delayed loading. Immediate **Corticobasal® Implants** were placed post-extraction without grafting. Final restoration included a ceramic prosthesis for the upper jaw and a graphene prosthesis for the lower jaw, ensuring a graftless & functional outcome.

Dr Vivek Gaur

Pre-op XRAY
Significant Bone Loss in Both Jaws



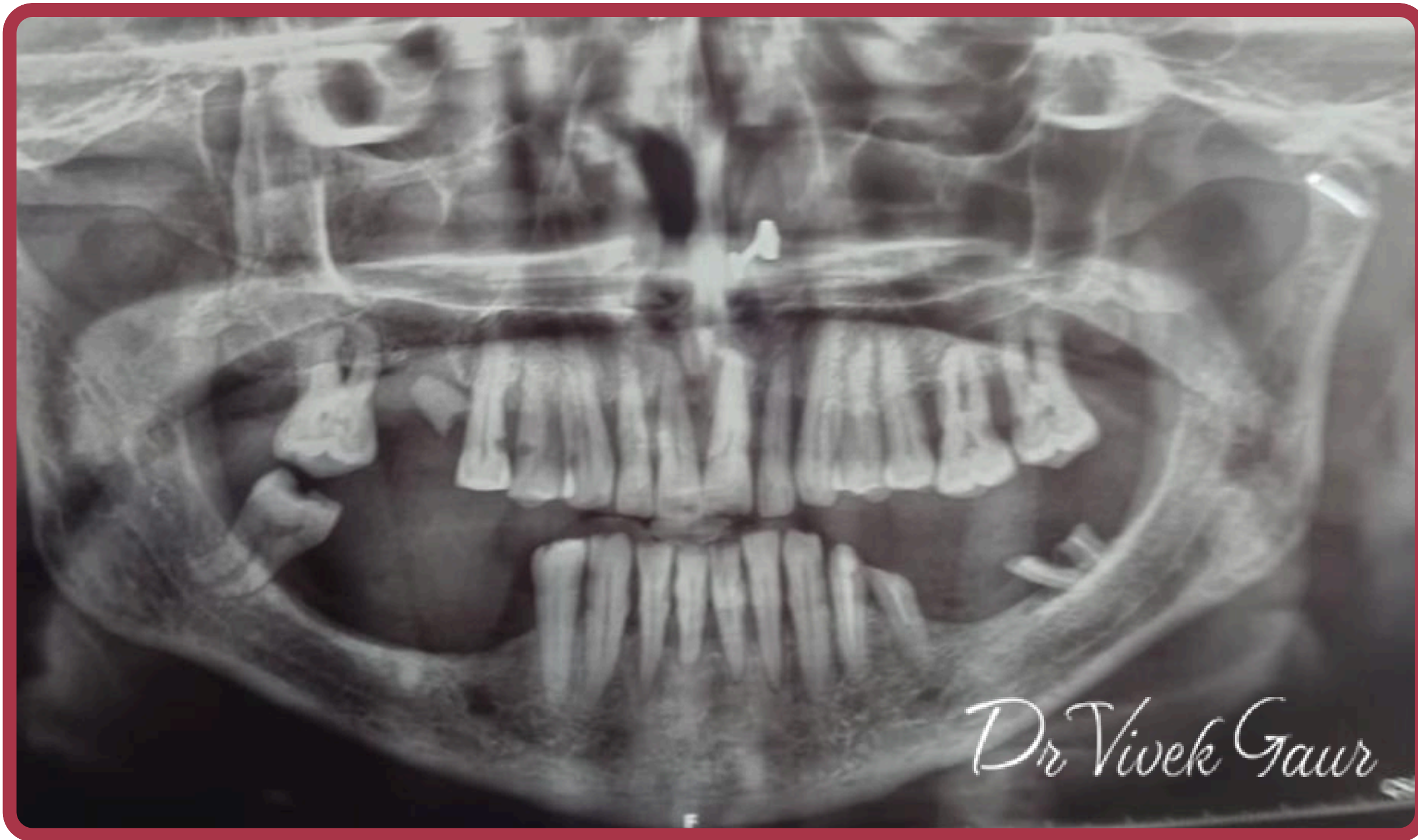

Dr Vivek Gaur

Post-op XRAY



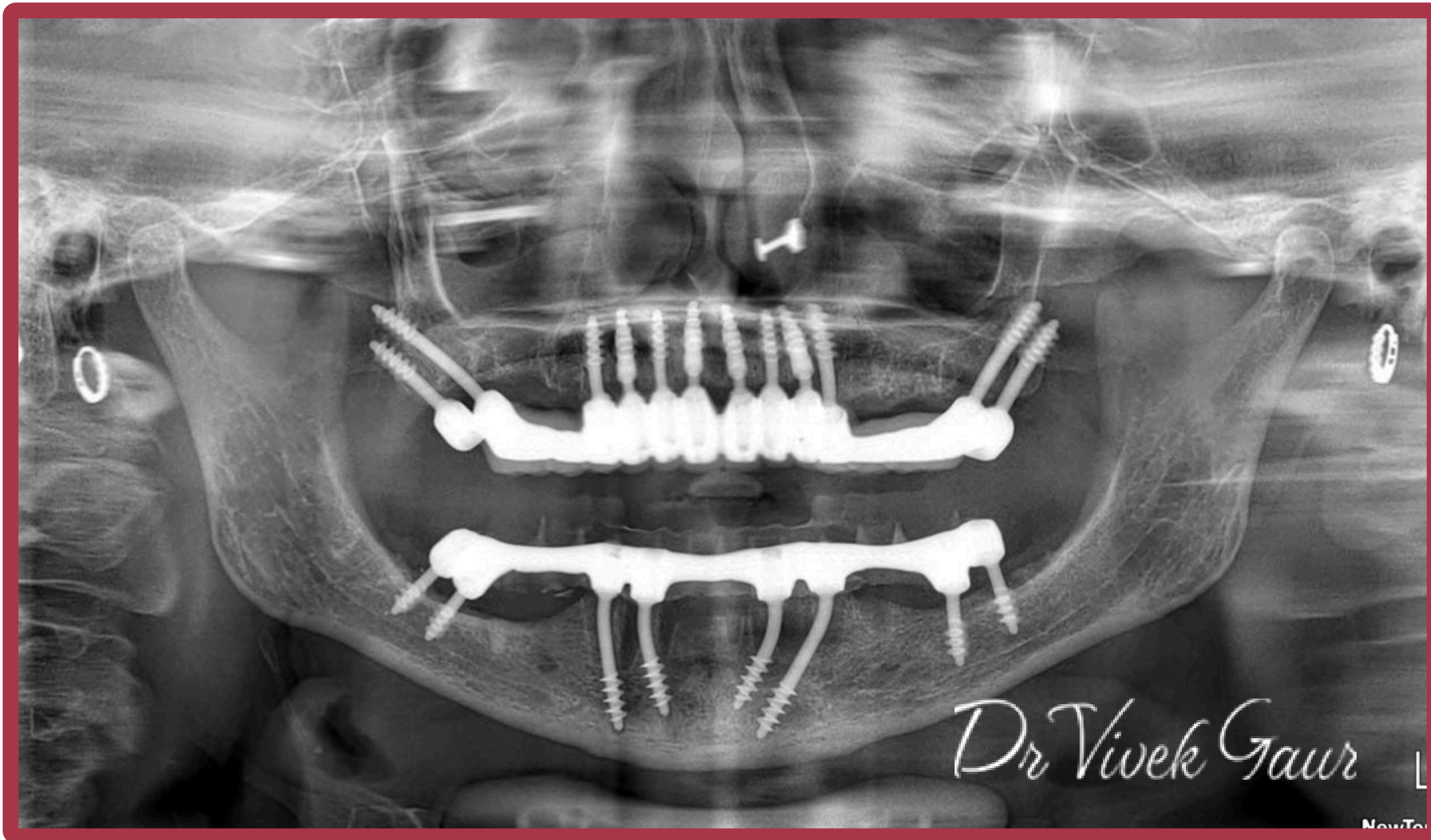

www.drivekgaur.com

Dr Vivek Gaur

Before



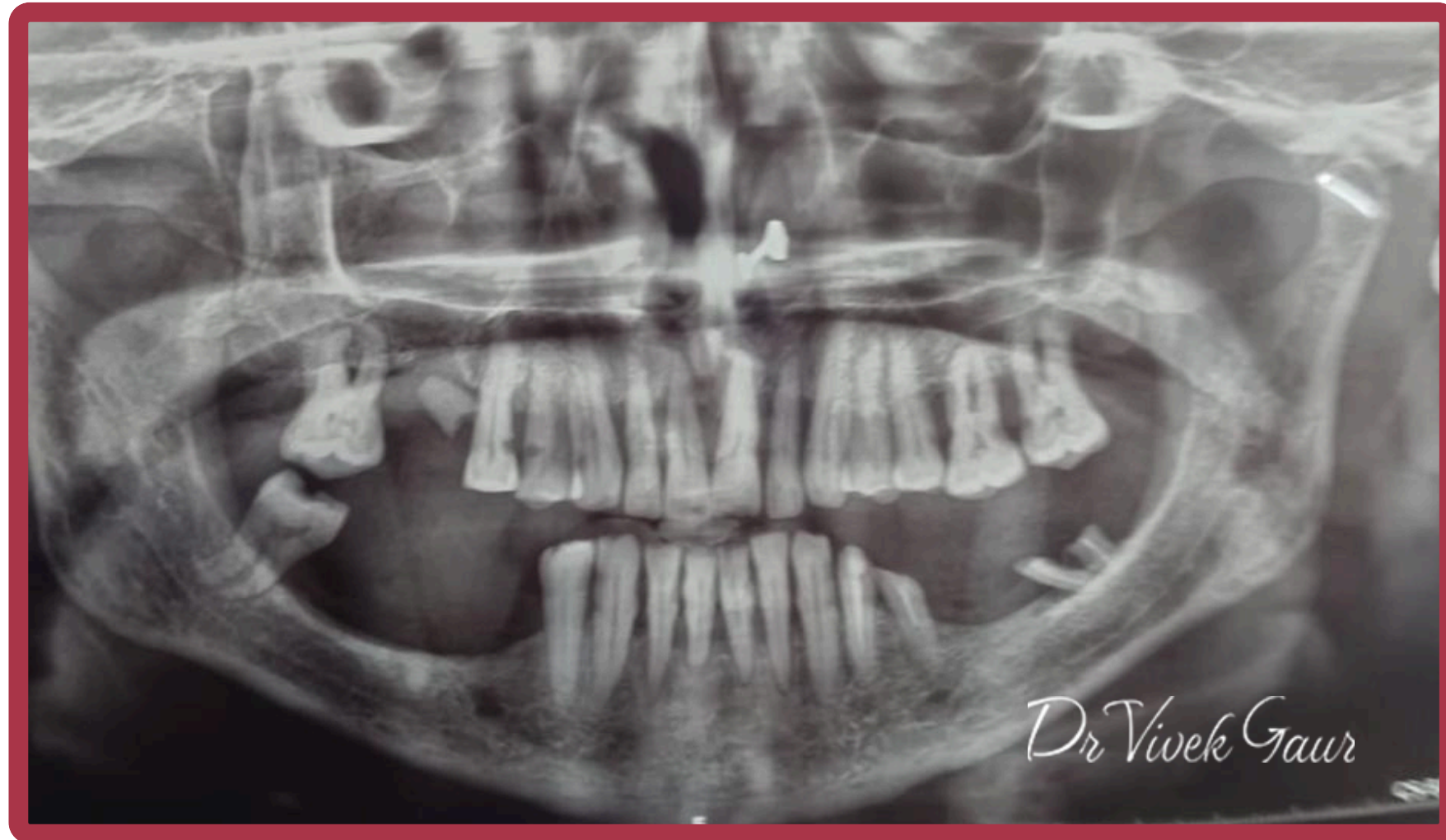

After



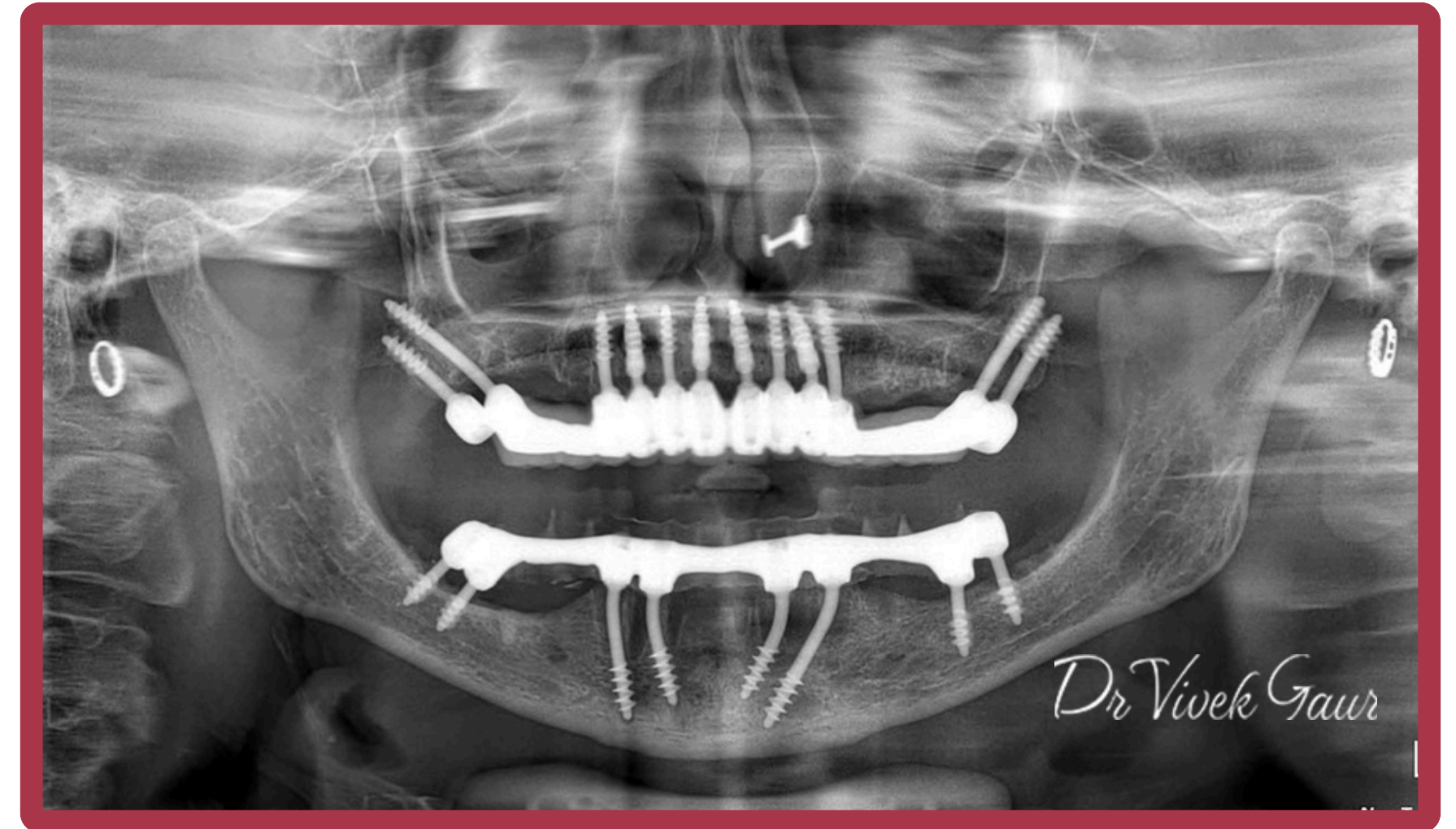

Dr Vivek Gaur

Multiple Infected Teeth with Periodontal Disease



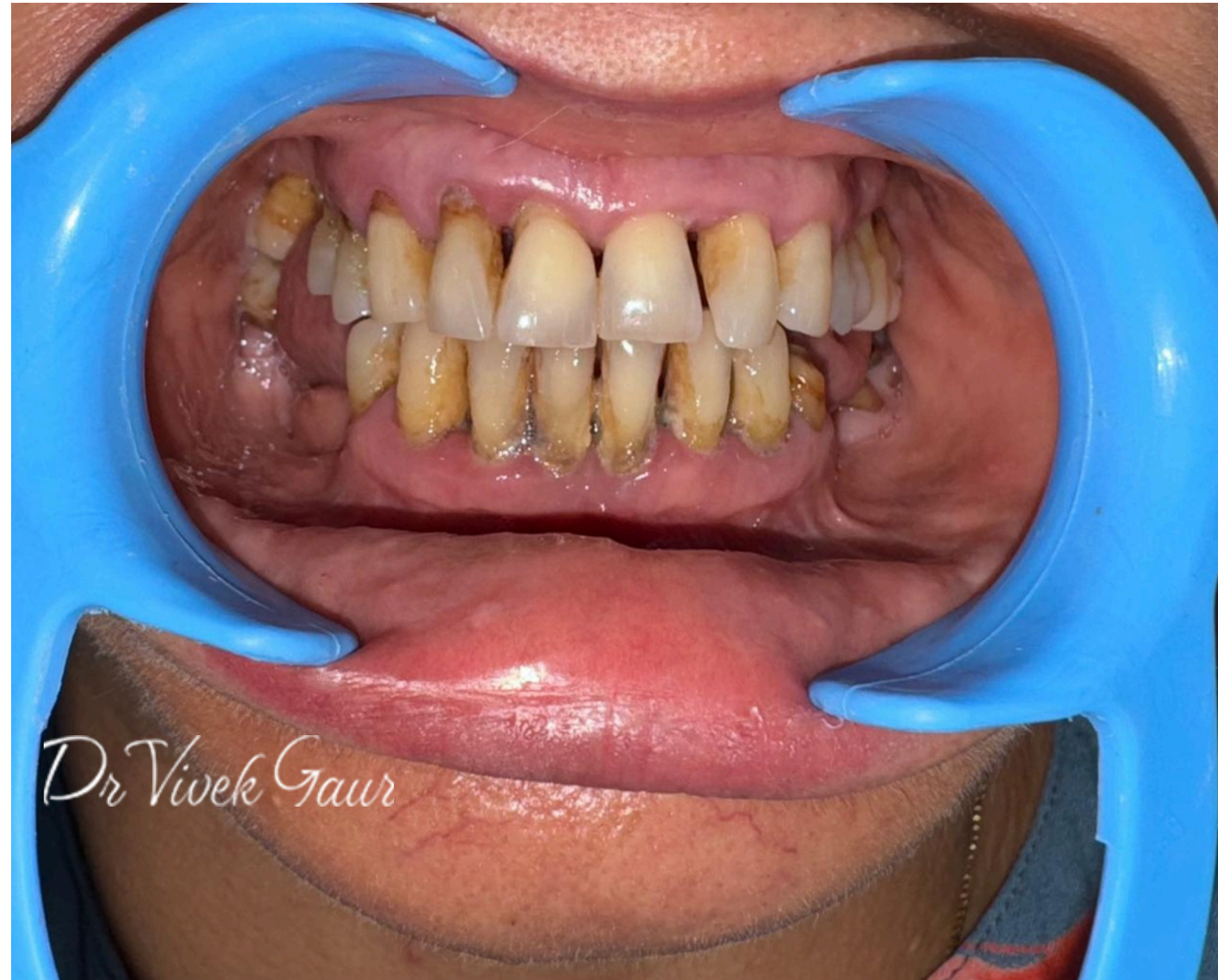

Dr Vivek Gaur

Dr Vivek Gaur

Implant Supported Prosthesis in 48 Hours



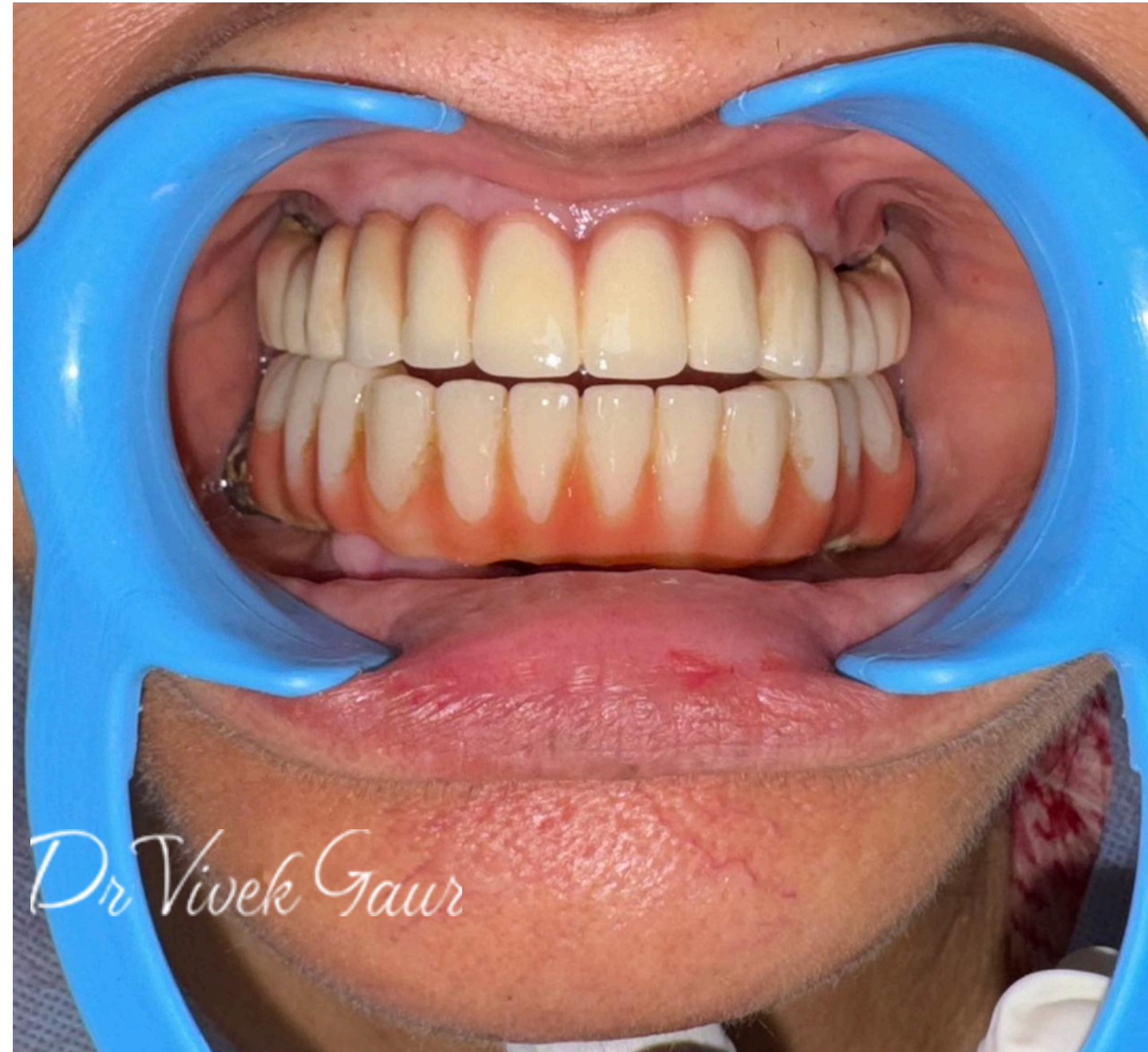

Upper Jaw: Ceramic

Lower Jaw: GCam

www.drivekgaur.com

Dr Vivek Gaur

Before



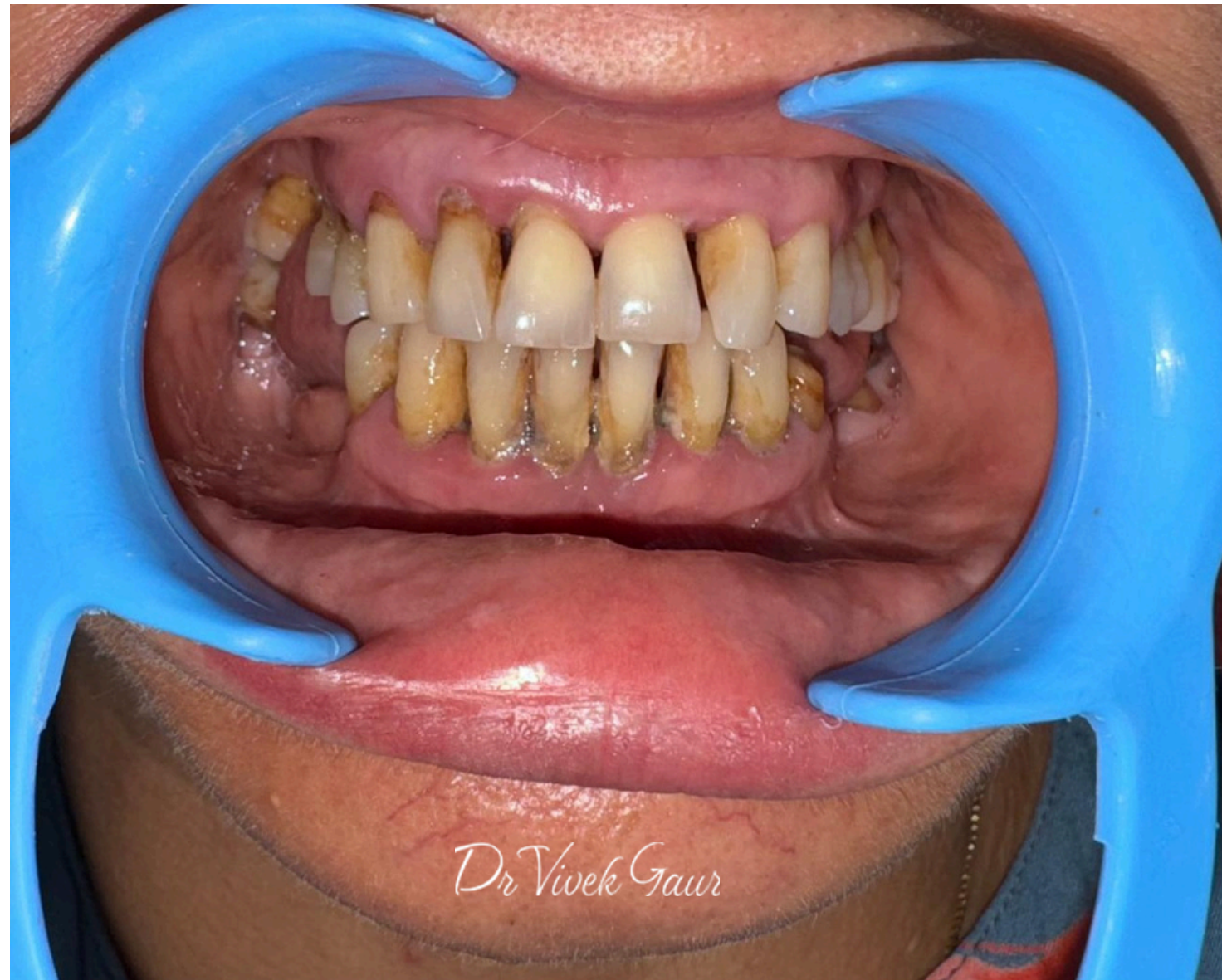

After



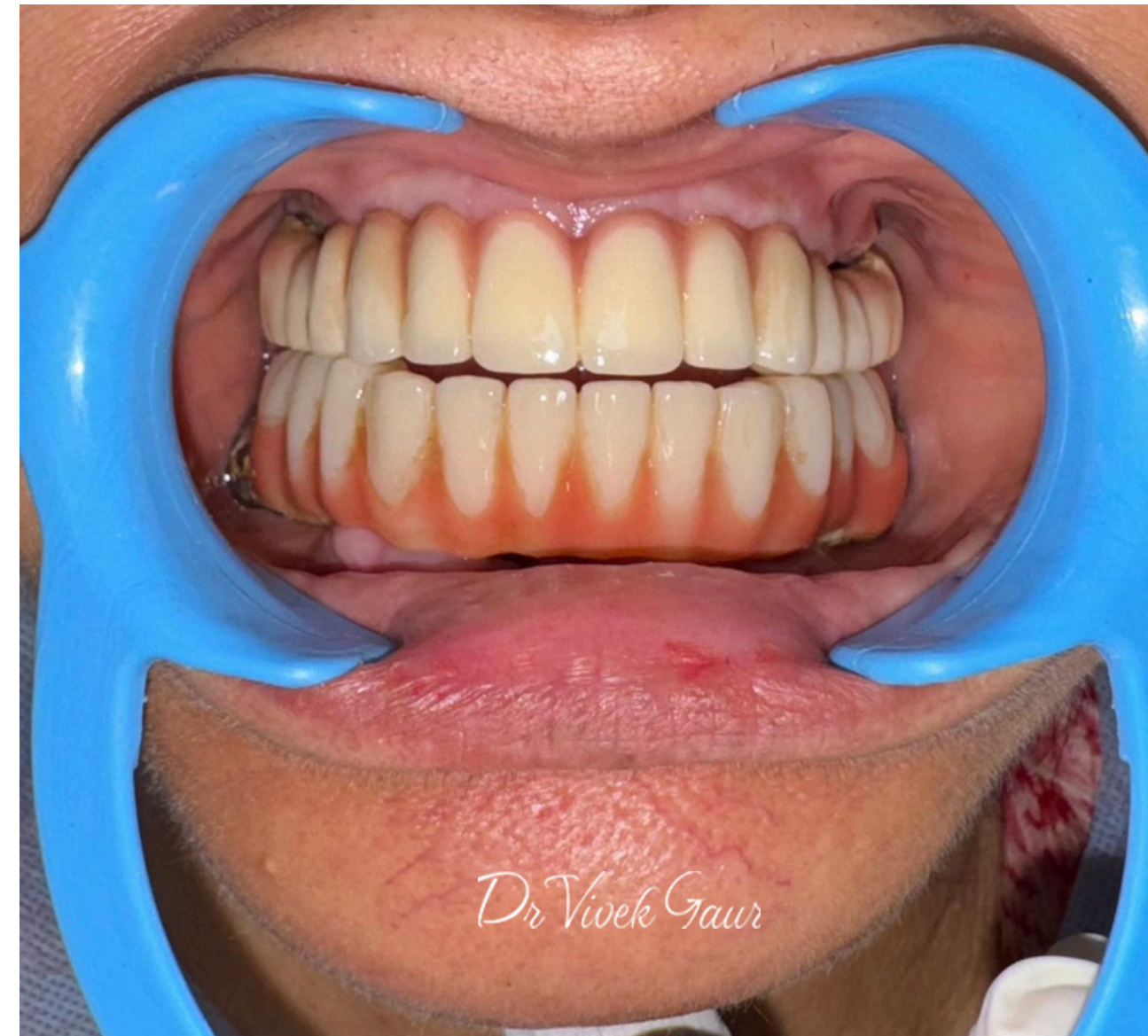

www.drivivekgaur.com